

## Transient Global Amnesia Caused by Bilateral Medial Temporal-Lobe Infarction

UnKyu Yun, Inha Hwang, Sang-Won Ha

Department of Neurology, Veterans Health Service Medical Center, Seoul, Korea

Transient global amnesia (TGA) is defined by a sudden onset of anterograde and retrograde amnesia that lasts up to 24 h. The clinical feature of this syndrome has been discussed in recent studies. Several etiological factors, such as epileptic phenomena, migraine-related mechanisms, focal ischemia, and venous flow abnormalities, have been implicated in its pathophysiology.<sup>1</sup>

A 68-year-old male visited our emergency room with temporary memory loss. He was taking medications for hypertension and benign prostate hypertrophy. His guardian described that the patient complained of a sudden onset of lightheadedness and mild headache while watching television the night prior to admission. After waking up the next day, he could not remember the events of the previous night and asked



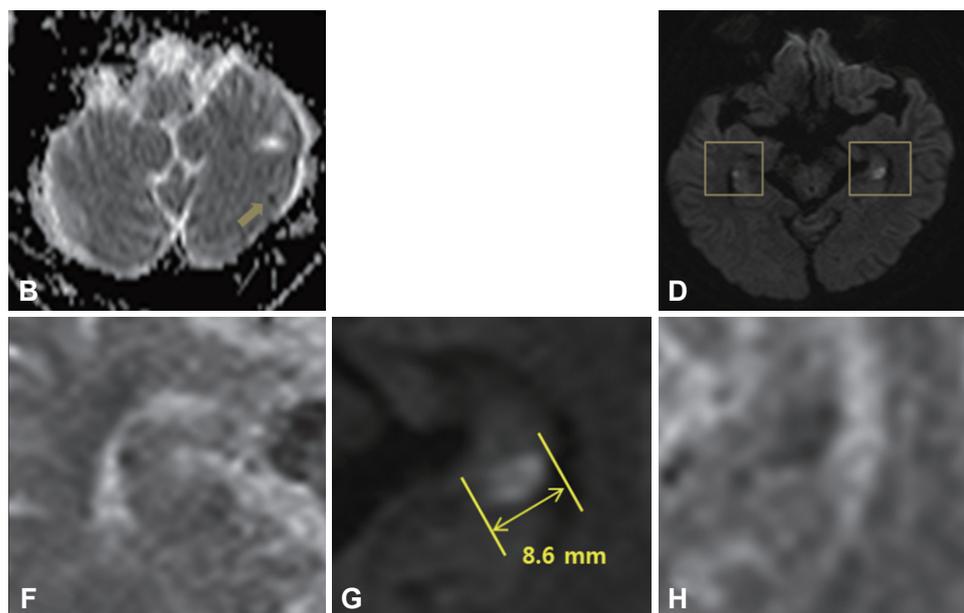

**Fig. 1.** Brain images. DWI (A) after 12 h from symptom onset reveals a small lesion of high signal intensity in the left cerebellum (arrow) with an ADC map showing the corresponding lesion (B). The arrow indicates changes in the signal intensity. DWI (C, D) shows high signal intensity in right medial temporal lobe (arrow) and the bilateral medial temporal lobe, inside the marked squares. Magnified DWI and ADC of the bilateral hippocampus lesion marked with squares in figure (D) show 3.5 mm-sized round signal changes in the right hippocampus (E, F) and 8.6 mm-sized ovoid signal changes in the left hippocampus (G, H). ADC: apparent diffusion coefficient, DWI: diffusion-weighted imaging.

**Received:** December 14, 2017 **Revised:** December 26, 2017 **Accepted:** December 26, 2017

**Correspondence:** Sang-Won Ha, MD, Department of Neurology, Veterans Health Service Medical Center, 53 Jinhwangdo-ro 61-gil, Gangdong-gu, Seoul 05368, Korea

**Tel:** +82-2-2225-1324, **Fax:** +82-2-2225-1324, **E-mail:** hippocam@naver.com

© This is an Open Access article distributed under the terms of the Creative Commons Attribution Non-Commercial License (<http://creativecommons.org/licenses/by-nc/4.0>) which permits unrestricted non-commercial use, distribution, and reproduction in any medium, provided the original work is properly cited.

repetitive questions despite being provided with correct answers. Upon admission, he could not recall details of the night before the admission. He had no recent history of head trauma or seizure. Neurologic examination showed no focal neurological signs.

The patient scored 21 points on the Korean version of Mini-Mental Status Examination and 2 points on Global Deterioration Scale. These findings were indicative of mild cognitive impairment, considering his age and level of education (9 years).

The patient was diagnosed with clinically typical TGA. Diffusion-weighted images obtained 12 h from the onset of symptoms revealed lesions with high signal intensity in the left cerebellum and localized lesions in the bilateral temporal lobe. Corresponding lesions showed decreased values in apparent diffusion coefficient maps (Fig. 1).

Typical findings of diffusion-weighted imaging in more than one-third of patients with transient complete amnesia include unilateral, 2–3 mm diffusion-limiting lesions in the cor-

nu ammonis 1 area of the hippocampus. Diffusion-weighted MRI of the brain performed between 24 h and 72 h after the onset of symptoms revealed a high detection rate. However, these findings may not be detected on images obtained earlier.<sup>1,2</sup>

Therefore, TGA is attributed to an unspecified ischemic injury or delayed neuronal injury unlike a typical ischemic stroke. However, typical cerebral infarction was observed in the patient in question, suggesting that TGA may be associated with various mechanisms of onset.

#### Conflicts of Interest

The authors have no financial conflicts of interest.

#### REFERENCES

1. Bartsch T, Deuschl G. Transient global amnesia: functional anatomy and clinical implications. *Lancet Neurol* 2010;9:205-214.
2. Yang Y, Kim S, Kim JH. Ischemic evidence of transient global amnesia: location of the lesion in the hippocampus. *J Clin Neurol* 2008;4:59-66.